Prevalence of Sarcocystosis in Buffalo Meat in Major Cities of India

C. Ramakrishna*, S. Vaithiyanathan, M. Muthukumar, L. R. Chatlod, P. Lavanya, V. V. Kulkarni

ICAR - National Research Centre on Meat, Hyderabad - 500092, India

ABSTRACT

A total of 1,949 oesophagus and 355 meat samples (massetter or cervical region) collected from slaughtered buffaloes were examined by naked eye for presence of Sarcocysts (macro cysts) in different cities (Hyderabad, Mumbai, Kolkata and Delhi) of India. The overall prevalence of Sarcocysts (macro cysts) was 23.87%. A total of 102 tissue samples from oesophagus were subjected to histomorphological examination. The overall prevalence of Sarcocysts (micro cysts) was 60.78%.

Keywords: Sarcocystosis, Sarcocysts, Buffalo, Meat

Received: 02.11.2017 Accepted: 05.02.2018

India has a huge livestock wealth and ranks first in the world for buffalo population (108.7 millions in the year 2012). India has the distinction of producing largest amount of buffalo meat in the world (1.61 million tonnes in the year 2015-16). In the year 2016-17, India's export of buffalo meat touched a record of Rs. 26,161 crores exporting 13,23,576 MT of buffalo meat. Buffalo meat is one of the largest commodities exported from India mainly to Middle East and South East Asian nations (APEDA, 2016).

Sarcocystosis is an important problem associated with export of buffalo meat. For the first time, Sarcocystis cysts were discovered in the striated muscles of mice by Meischer in 1834. Thereafter, the protozoan parasite has been described in several domestic and wild animals throughout the world. The parasite has an obligatory two host life cycle having prepredator relationships. Herbivores and omnivores act as the intermediate hosts, acquire infection by ingesting the sporocysts which are shed in the feces of carnivores (dogs and cats) known to act as definitive hosts. The distribution of Sarcocystis in intermediate hosts is recorded in various organs i.e., heart, oesophagus, diaphragm, tongue, ocular, thigh and tail muscles. On the other hand, definitive hosts become infected with Sarcocystis by ingesting the sarcocysts in the muscles of intermediate hosts. Stray dogs play a main role in transmission of infection, as they can be easily seen eating meat offal nearby slaughter houses (Dubey et al., 2016). In India, the incidence of Sarcocystosis in buffaloes was found to be very high. It was 86.6% in Orissa (Mohanty et al., 1995), 79.9% in Andhra Pradesh (Venu and Hafeez, 2000), 66.42% in Andhra Pradesh (Jyothisree et al., 2018) 59% in Bihar (Sahai et al., 1982) and 80% in Madhya Pradesh (Ghoshal *et al.*, 1986). A variety of species of Sarcocystis have been found in cattle, buffaloes, sheep, goats, horses and pigs (Seleque, 1990). Major Sarcosysts of buffaloes are 1) *S. fusiformis* (Definite host – cat), 2) *S. levinei* (Definite host – dog) and 3) *S. hominis* (Definite host – Man).

A total of 1,949 oesophagus and 355 meat samples (Massetter or cervical region) collected from slaughtered buffaloes were examined by naked eye for the presence of Sarcocysts (macro cysts) in different cities (Hyderabad, Mumbai, Kolkata and Delhi) of India during the period from April, 2014 to March, 2016. About 15 cm length of oesophagus was collected from each slaughtered buffalo. The contents in the lumen of oesophagus were removed and incised with scissors along the length of the oesophagus so that the oesophagus can be spread on examination table. The mucosa was removed. Observed for presence of Sarcocysts on submucosal area and also on serosal area of oesophagus. Few incisions were made perpendicular to the length of oesophagus with scalpel about 1 cm apart for facilitating to locate Sarcocysts embedded deep in the muscle of oesophagus. Similarly, the meat samples collected from masseter region or cervical region were incised about 1 cm apart with a scalpel and observed for presence of Sarcocysts (macro cysts).

Fourteen oesophagus tissue samples where large Sarcocysts were observed, seven oesophagus tissue samples where small Sarcocysts were observed and 81 tissue samples where no Sarcocysts were observed on naked eye examination were processed for histological examination. About 3 cm X 1 cm length of oesophagus wall was collected and fixed in 10% buffered formal saline. They were processed routinely for

^{*}Corresponding author E-mail address: drcramakrishna@gmail.com

making 5μ thick paraffin sections and stained with Haematoxolin and Eosin. The stained microslides were examined under microscope for presence of Sarcocysts (micro cysts).

Highest percentage of Sarcocysts was recorded in Mumbai (29.45%; 149 positives out of 506) and lowest from Delhi (8.97%; 7 positives out of 78) (Table 1). The Sarcocysts were few to plenty and of different sizes and shapes (cucumber seed shape or round or oval). In some animals, uniform sized Sarcocysts were present and in some other animals, Sarcocysts of different sizes were present in same animal. They were present on the surface of submucosal area (Fig. 1) or serosal area (Fig. 2) or embedded deep in oesophagus wall (Fig. 3). They were present in meat collected from cervical region or masseter region (Fig. 4).



Fig1. Different sizes and shapes of Sarcocysts



Fig. 2. Sarcocysts in mucosal area of oesophagus



Fig. 3. Sarcocysts in serosal area of oesophagus

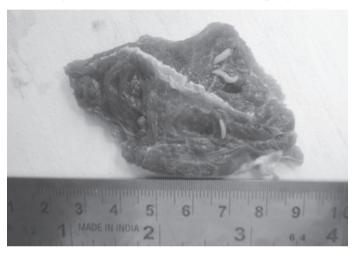

Fig. 4. Sarcocysts in meat

23.87% of the buffaloes examined at different cities of India showed grossly visible Sarcocysts indicating the severity of the problem associated with economic loss due to condemnations (Table 1). The prevalence was comparatively higher in oesophagus (26.89%) than meat samples (7.32%). This might be due to higher predilection of Sarcocysts in oesophagus and larger sample size (1,949 oesophagus samples) of oesophagus examined compared to meat samples. The prevalence was higher in Mumbai (29.45%) and Hyderabad (24.64%) followed by Kolkata (15.88%) and lowest in Delhi (8.97%). The lowest prevalence at Delhi might be due to small

Table 1: Overall prevalence of Sarcocysts (macro cysts) in oesophagus and meat / muscle of buffaloes on naked eye examination

| S. No. | City | Total no. of oesophagus & meat / muscle examined | No. of oesophagus and meat / muscle positive | Positive percentage |
|--------|-----------|--|--|---------------------|
| 1 | Hyderabad | 1,380 | 340 | 24.64 |
| 2 | Mumbai | 506 | 149 | 29.45 |
| 3 | Kolkata | 340 | 54 | 15.88 |
| 4 | Delhi | 78 | 7 | 8.97 |
| | Total | 2,304 | 550 | 23.87 |
| | | | | |

sample size (78 buffaloes). Out of 102 oesophagus tissue samples examined histologically, Sarcocysts were observed in 60.78% of tissues. The microcysts were invariably present in all the samples where grossly visible macrocysts were present and also in 50.62% of the samples where grossly visible macrocysts were absent. As per literature available, S. fusiformis cysts are macrocysts and S. levinei and S. hominis cysts are microcysts. Literature also says that it is impossible to identify the species of Sarocysts on gross morphological examination (Dubey et al., 2016). Based on the above results, it is not clear whether microcysts present belong to initial growing stages of S. fusiformis or adults of S. levinei and S. hominis. Prevalence of Sarcocystosis in buffaloes was described in Egypt (El Dakhly et al., 2011), Vietnam (Huong, 1999) and Turkey (Retzlaff and Weise, 1969). In India, the incidence of Sarcocystosis in buffaloes was found to be very high. It was 86.6% in Orissa (Mohanty et al., 1995), 79.9% in Andhra Pradesh (Venu and Hafeez, 2000), 66.42% in Andhra Pradesh (Jyothisree et al., 2018) 59% in Bihar (Sahai et al., 1982) and 80% in Madhya Pradesh (Ghoshal et al., 1986). The zoonotic importance of the disease was also described in India and abroad (Shah, 1987; Jain and Shah, 1987; Juyal and Bhatia, 1989, Hu, 2003). For prevention of Sarcocysts in buffaloes, it is suggested not to contaminate the stools of definite hosts (dog, cat, human etc.) with the fodder of buffaloes and the meat / offals of buffalo is to be thoroughly heated/cooked at $> 70^{\circ}$ C for at least 30 minutes for breaking the life cycle.

High prevalence of Sarcocysts (23.87% macro cysts and 60.78% of micro cysts) was noticed in slaughtered buffaloes at different cities (Hyderabad, Kolkata, Mumbai and Delhi) of India. The value of buffalo meat is reduced due to presence of Sarcocysts unaesthetically.

ACKNOWLEDGEMENTS

The authors are grateful to Agricultural and Processed food products Export Development Authority (APEDA) for financial support and Director, ICAR – National Research Centre on Meat for providing facilities.

REFERENCES

- APEDA Annual Report (2016), Ministry of Commerce, Govt. of India. 3rd Floor, NCUI Building, 3, Siri Institutional area, August Kranti Marg (Opposite: Asiad Village) New Delhi 110 016, India
- Dubey JP, Calero-Bernal R, Rosenthal, BM, Speer, CA and Fayer R (2016) Sarcocystosis of animals and man. 2^{nd} Edition. C. R. C. Press Inc. Boca, Raton

- El-Dakhly KM, El-Nesr KA, El Nahass E, Hirata A, Sakai H and Yanai T (2011) Prevalence and distribution patterns of Sarcocystis species in buffaloes in Beni Suef, Egypt. Trop Anim Health Prod 43: 1549-54
- Ghoshal S B, Joshi S C and Shah H L (1986) A note on the natural occurrence of Sarcocystosis in buffaloes (*Bubalus bubalis*) in Jabalpur region, M.P. Indian Vet J 63: 165 166
- Hu JJ (2003) Experimental *Sarcocystis hominis* infection in a water buffalo (*Bubalus bubalis*) J Parasitol 89: 393 394
- Huong LTT (1999) Prevalence of *Sarcocystis spp.* in water buffaloes in Vietnam Vet Parasitol 86: 33 39
- Jain PC and Shah HL (1987) *Sarcocystis hominis* in cattle in Madhya Pradesh and its public health importance Indian Vet J 64: 650 654
- Juyal PD and Bhatia BB (1989) Sarcocystosis: an emerging zoonosis. Indian Vet Med J 13: 66-9
- Jyothisree Ch, Venu R, Samatha V, Malakondaiah P and Rayulu V C (2018) Prevalence and microscopic studies of sarcocystis infection in naturally infected water buffaloes (*Bubalus bubalis*) of Andhra Pradesh J Parasit Dis 41: 476 482
- Mohanty BN, Misra SC, Panda DN and Panda MR (1995) Prevelence of Sarcocystis infection in ruminants in Orissa Indian Vet J 72: 1026 – 1036
- Retzlaff N and Weise E (1969) Sarkosporidien bein wasser buffel (*Bubalus bubalis*) in der turkey. Ber Munch Tierarztl Wschr 82: 283 – 286
- Sahai BN, Singh SP, Sahay MN, Srivastava PS and Juyal PD (1982) Note on the incidence and epidemiology of Sarcocystic infection in cattle, buffaloes and pigs in Bihar. Indian J Anim Sci 52: 1005 1006
- Saleque A (1990) Studies on some aspects of epidemiology of Sarcocystis in river buffaloes (*Bubalus bubalis*) and domestic pig with a reference to Eimeria infection in buffaloes. Pantnagar: GB Pantnagar Univ. of Agriculture and Technology. Ph.D Thesis.
- Shah H L (1987) An integrated approach to study of zoonoses J Vet Parasitol 1: 7 12
- Venu R and Hafeez Md (2000) Prevalence of Sarcocystis infections in slaughtered domestic ruminants in Tirupati (A.P) Indian Vet J 77: 165 166